

Fig. 1

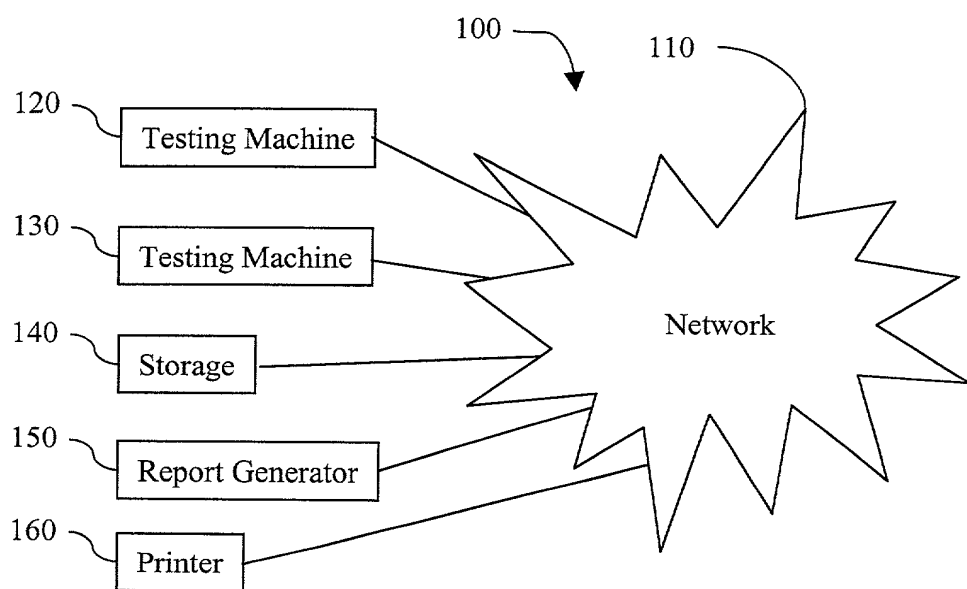

Fig. 2

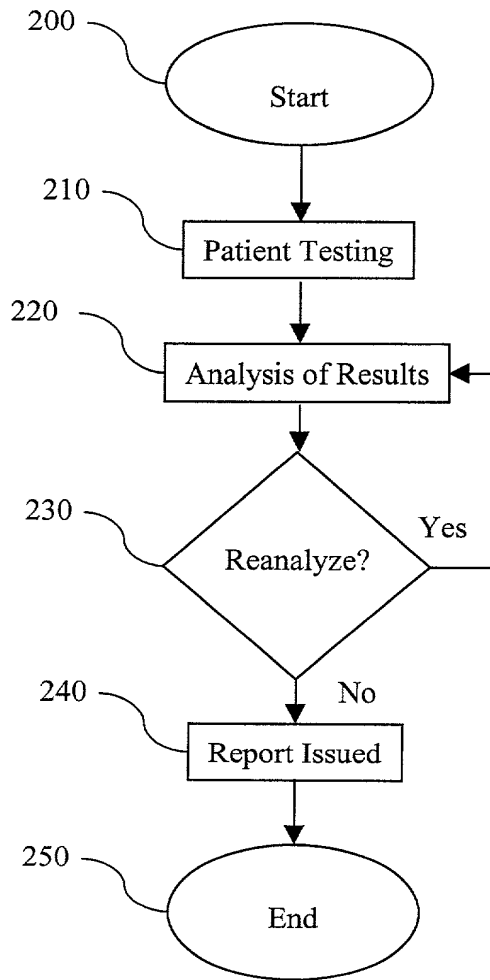

Fig. 3

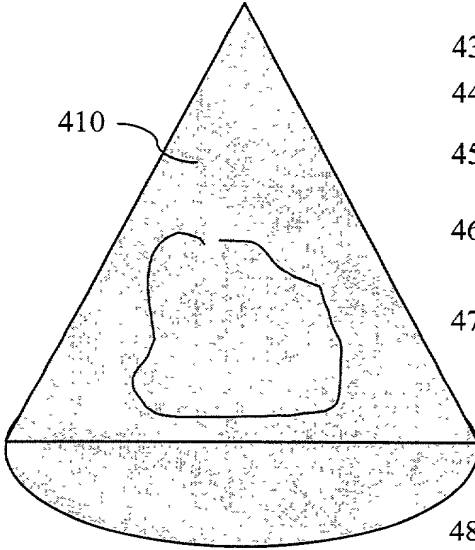


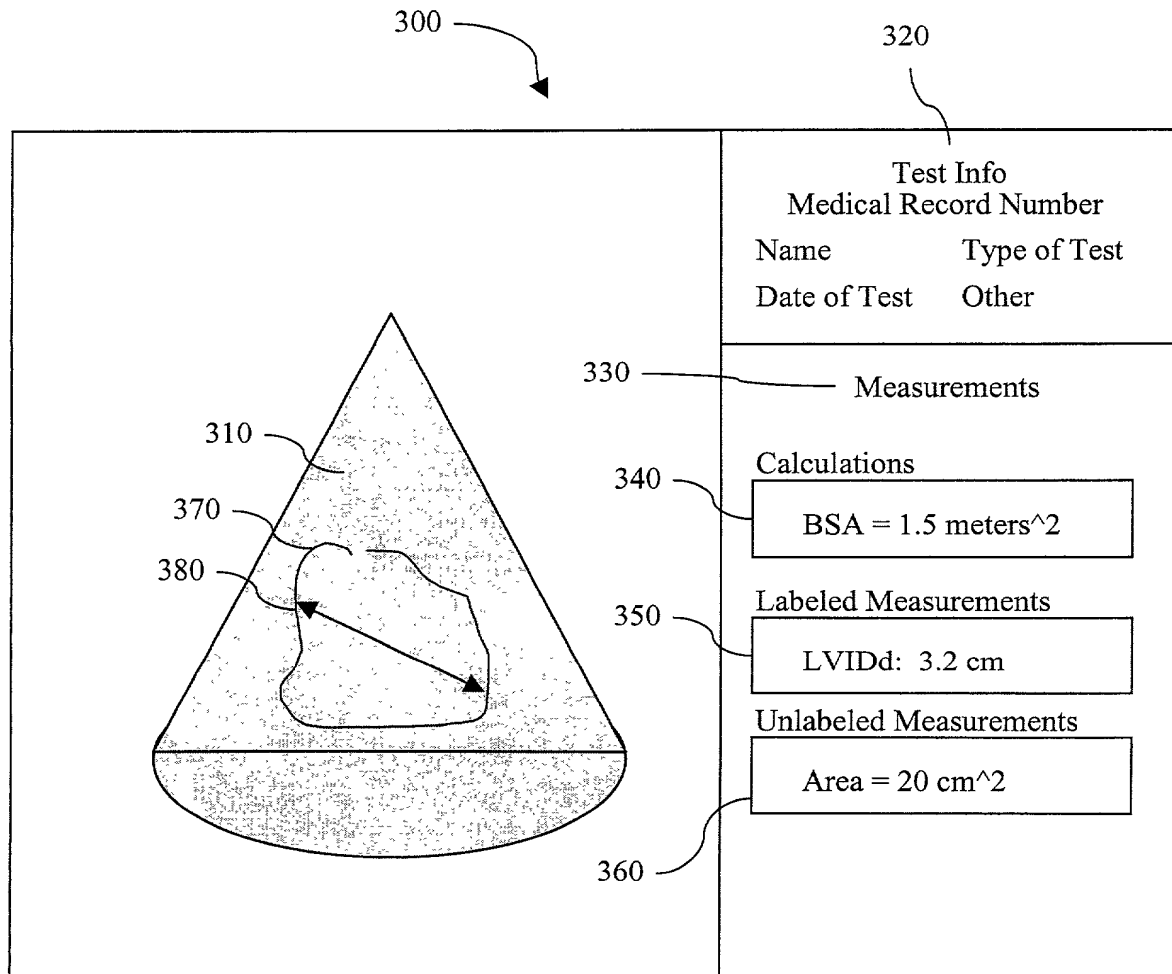

Fig. 4



Test Info

Medical Record Number

Name                      Type of Test

Date of Test              Other

430                      Diagnosis

440                      LV-0123 Apex Not Visualized.

450                      LV-0124 No Thrombus.

460                      LV-0125    Apical Thrombus

470                      LV-0139 A    VSD is Present.

480                      LV-0140 The VSD is    .

490                      LV-0990 Abnormal Left Ventricle  
Size, Measurement = <LVIDd>.

Fig. 5

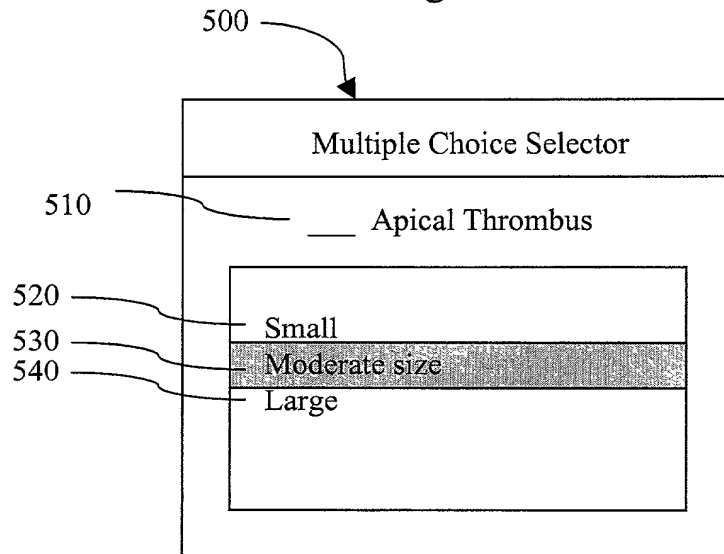

Fig. 6

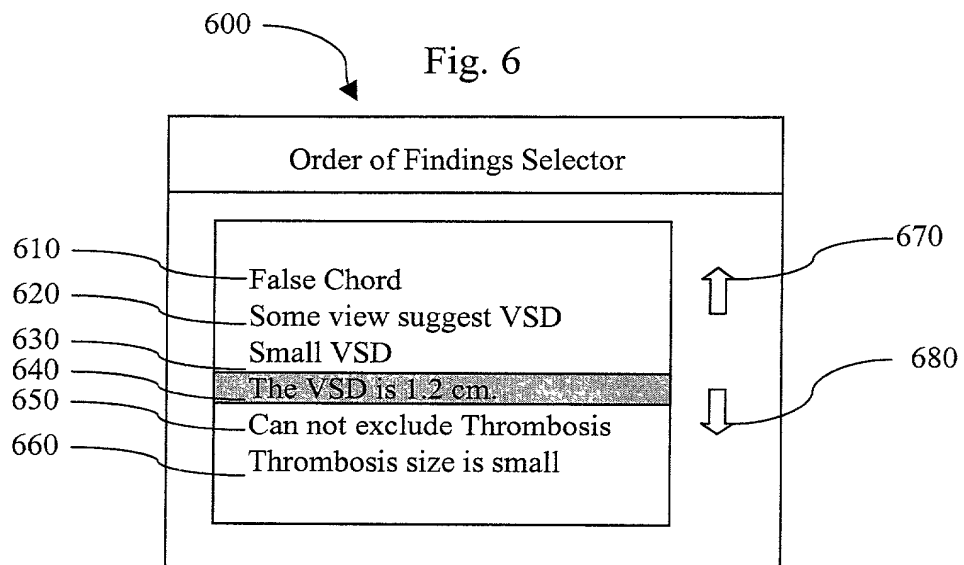

Fig. 7

600

Medical Testing Report

Name

Type of Test

Date of Test

Other

610

Interpretations

620

There is a large ventricular septal defect.

Abnormal Left Ventricle Size. The ventricle measures 8.7 cm at a standard diameter. A normal ventricle measures 5.0-7.0 cm.

Measurements and Calculations

630

Mmode/2D:

Doppler:

EchoCardiologist Signature:

640

Physician Certification: